

# NEGATIVE PRESSURE Wound therapy journal

VOLUME 7	ISSUE 1	MA	ARCH 2020

OPEN ACCES ACADEMIC JOURNAL I ISSN 2392-0297

#### TABLE OF CONTENTS\_\_\_\_\_

#### CASE REPORTS

#### TOOLS AND TECHNIQUES

#### JOURNAL EDITORIAL BOARD

Editor in Chief		Dr. Mankowski Bartosz	Poznań, Poland
Prof. Tomasz Banasiewicz	Poznań, Poland	Prof.Marciniak Ryszard	Poznań, Poland
		Prof. Niezgoda Jeffrey A.	West Allis, USA
Statistics Editor		Prof. Malinger Stanisław	Poznań, Poland
Prof. Elżbieta Kaczmarek	Poznań, Poland	Prof. Oszkinis Grzegorz	Poznań, Poland
Managing Editor		Prof. Pramod Kumar	Saudi Arabia
Wojciech Francuzik	Poznań, Poland	Prof. Georgi Popivanov,	Sofia, Bulgaria
Editorial Board		Prof. Runkel Norbert	Villingen-Schwenningen, Germany
Prof. Becker Rolf	Koln, Germany	Prof. Salomone Di Saverio,	Bologna, Italy
Dr. Bobkiewicz Adam	Poznań, Poland	Prof. Sopata Maciej	Poznań, Poland
Dr. Borejsza Wysocki Maciej	Poznań, Poland	Prof. Szmeja Jacek	Poznań, Poland
Prof. Cirocchi Roberto	Perugia, Italy	Prof. Toth Csaba	Debrecin, Ungarn
Dr. Cybułka Bartosz	Gorzów Wielkopolski, Poland	Dr. Trueman Paul	Hull, UK
Prof. Drews Michał	Poznań, Poland	Dr. Trzeciak Piotr	Belchatow, Poland
Prof. Duteille Franck	Nantes, France	Prof. Siemionow Maria	Cleveland, USA
Prof. Dziki Adam	Łódź, Poland	Prof. Stojcev Zoran	Słupsk, Poland
Prof. Fraccalvieri Marco	Torino, Italy	Dr. Sukhbir Singh New	Delhi, India
Prof. Heiney Jake P.	Lambertville, USA	Prof. Szczepkowski Marek	Warszawa, Poland
Prof. Hudson Donald	Cape Town, South Africa	Prof. Szentkereszty Zsolt	Debrecin, Ungarn
Prof. Hutan Martin	Bratislava, Slovakia	Dr. Dominik Walczak	Łódź, Poland
Prof. Ichioka Shigeru	Saitama, Japan	Prof. Wallner Grzegorz	Lublin, Poland
Prof. Kościński Tomasz	Poznań, Poland	Prof. Wild Thomasz	Hamburg, Germany
Dr. Krokowicz Łukasz	Poznań, Poland	Prof. Veverkowa Lenka	Brno, Czech Republic
Prof. Krokowicz Piotr	Poznań, Poland	Prof Angel Zorraquino	Bilbao, Spain
Prof. Larichev B. Andreia	Jaroslav Russi	Prof. Zhou Ye-ping	Beijing, China
Prof Mike G. Laukoetter	Muenster, Germany	Dr. Zieliński Maciej	Poznań, Poland
	5	-	

#### PUBLISHER

The Medigent Foundation deals with the introduction of new technologies in medicine. Mobile applications that support doctors' decisions are of particular importance to us. To date, the Foundation has completed several projects with international partners creating new solutions in the field of medicine and new technologies. We would like to invite all interested parties to cooperate: innovators, doctors and new partners, to create new tools and solutions for medicine.

Medigent - A foundation in which doctors create solutions for doctors

#### **SUBSCRIPTIONS**

Negative Pressure Wound Therapy Journal is published quarterly by Medigent Foundation in Poland. All content is publically aviable free of charge on the www.npwtj.com webpage. Readers who would like to be notified of new issues may register using a form on www.npwtj.com.

#### COPYRIGHT

All works published in this journal are shared under Creative Commons 4.0 Attribution Licence unless specified otherwise. Statements and opinions expressed in the articles and communications are those of the individual contributors and not the statements and opinion of the Publisher.

#### DISCLAIMER

We take no responsibility or liability for any damage or injury to persons or property arising out of the use of any materials, instructions, methods or ideas contained herein. We expressly disclaim any implied warranties of merchantability or fitness for a particular purpose.

#### CONTACT INFORMATION

#### Address:

Negative Pressure Wound Therapy Journal, Clinic of General Surgery, Gastroenterologic Onclology and Plastic Surugery, Przybyszewskiego 49, 60355, Poznań

Telephone: +48 61-869-12-75

Fax: +48 61-869-16-84

Electronic mail: editor@npwtj.com

Web: www.npwtj.com

#### **Publisher:**

Medigent Foundation NIP: 779 245 69 65 ul.Grunwaldzka 66/2 Poznań, 60-311 Poland www.medigent.org

#### TRADEMARKS

Trademarked names appearing in the pages of NPWTJ are property of their owners. The following list should not be considered complete: V.A.C. is a trademark of Kinetic Concepts, Inc.; Pico is a trademark of Smith & Nephew.

> ACKNOWLEDGEMENTS Cover: Joanna Francuzik

#### **SUBMISSIONS**

Editors of NPWT wellcome all authors to submit their works for publication in the NPWT journal. We provide a thorough peer review and best recogniton of your work. Send your work to our office by logging into our website: **www.npwtj.com**. Please use our online form to speed up the process.

### Deferred anastomosis in severe secondary peritonitis using a temporary intestinal shunt – case series

Ignacio Rey-Simó, Alejandra García-Novoa, Jessica Correa-Marín, Alden Pool Gómez-Alférez

#### **CASE REPORT**

Abstract—Introduction: As part of the damage control surgery concept applied to the treatment of sepsis due to severe secondary peritonitis following intestinal perforation and/or in high-risk patients we describe the novel "temporary intestinal shunt" (TIS) technique with delayed intestinal anastomosis, as an alternative to primary anastomosis or enterostomy.

Material and Methods: We present three patients in whom urgent laparotomy was performed due to intestinal perforation, with intestinal resection and TIS.

Case reports:

- 1) Case 1: A 39-year-old male presented with acute myeloid leukemia M3 and generalized peritonitis, sigmoid colon perforation and secondary jejunal loop involvement. In view of these findings, we performed 10 cm jejunal resection with TIS placement, sigmoid colon resection, and negative pressure therapy (NPT). Reoperation after 48 hours showed no evidence of peritonitis, so a manual jejuno-jejunal anastomosis and terminal colostomy were performed.
- 2) Case 2: A 65-year-old woman treated with corticosteroids presented with a pneumoperitoneum secondary to a road traffic accident. Urgent laparotomy revealed a 2 cm jejunal perforation. Resection of the jejunal segment and TIS with NPT was performed. Exploration of the peritoneal cavity 96 hours later showed clinical improvement and a jejuno-ileal anastomosis was performed.
- 3) Case 3: A 73-year-old male was admitted due to intestinal subocclusion. Clinical deterioration occurred rapidly and we performed an urgent laparotomy diagnosing jejunal perforation secondary to torsion and ischemia of the affected loop, and generalized peritonitis. Intestinal resection and TIS with NPT placement were thus decided. Anastomosis and closure of the abdominal appendage were deferred until 96 hours after the first surgery.

Conclusion: Although the evidence we present is limited, we believe TIS to be an additional tool in damage control surgery. This staged management strategy allows definitive reconstruction with the patient in a more favorable physiological condition.

*Keywords*—temporary intestinal shunt, deferred anastomosis, severe secondary peritonitis, sepsis, negative pressure wound therapy

Manuscript received 12.11.2019; revised 23.03.2020. This work did not receive any financial support.

Author affiliations: General Surgeon; Department of General and Digestive Surgery, Hospital Universitario de A Coruña, Spain, (**IRS, AGN**); General Surgeon; Hospital Universitario del Valle, Cali, Colombia, (**JCM, APGA**)

\*Correspondence to: Ignacio Rey-Simó: ireysimo@gmail.com

#### INTRODUCTION

S EVERE sepsis secondary to intrabdominal infection has bad prognosis with mortality rate that could exceed 30%,<sup>1-3</sup> particularly in patients with intestinal perforation.<sup>4</sup> The treatment of severe sepsis includes source control, restoration of gastrointestinal function, systemic antimicrobial therapy and support of organ function. A great percentage of these patients will need more than one intervention to control the source of infection. Various strategies have been proposed as abbreviated laparotomy, planned reoperation and recently, damage control surgery (DCS), in which an early temporizing operation is performed, leaving the abdomen open, followed by a planned reoperation with the definitive repair. The damage control approach allows abbreviated surgery for temporary control of the source of insult by the means of the "open abdomen" technique. Leaving the abdomen open allows for the patient to be transferred to an ICU for the restoration of homeostasis followed by a return to the operation theatre 1 - 2 days later, when hemodynamic parameters have improved (pH, blood pressure, diuresis), for new surgical management with the definitive repair of organ defects.5,6

Any intestinal anastomosis has a certain risk of leakage, and although in small bowel anastomosis it is lower than in the colon, they can appear in 0.3% to 5.5% of cases, increasing the mortality up to three times.<sup>7</sup> Peritonitis, hypoxemia, metabolic acidosis and edema secondary to shock are intestinal leakage symptoms, particularly in an immunologically compromised patient.<sup>8</sup>

As part of the concept of DCS<sup>9, 10</sup> applied to the treatment of sepsis in the course of severe secondary peritonitis due to intestinal perforation in a high-risk patient (immunosuppressed, malnourished, elderly, SIRS, etc.), we describe a novel technique of "temporal intestinal shunt" (TIS) with delayed intestinal anastomosis as an alternative to the primary anastomosis or enterostomy creation.

#### MATERIAL AND METHODS

We present 3 patients operated at Coruña Hospital by the same surgeon. Urgent laparotomy was performed in all cases due to intestinal perforation followed by intestinal resection and TIS. In all cases, the decision of a delayed anastomosis was taken into account during the surgical procedure, assessing the patient's overall conditions (pH, diuresis, and the need

Medigent.org () DOI: 10.18487/npwtj.v7i1.55

Case 1 Case 2 Case 3 39 65 73 Age (years) Male Male Female Sex Disease history Acute myeloid leukemia Rheumatoid arthritis None Need for vasopressors in operating room No Yes No 7.30 7.28 Intraoperative pH 7.16 Intraoperative lactic acid 4 5 3 2 3 3 No. laparotomies ICU stay (days) 20 7 4 47 34 15 Hospital stay (days) Abdominal complications Acute cholecystitis and death No No

Table I CLINICAL CHARACTERISTICS OF THE PATIENTS

for vasopressors), associated comorbidities and the severity of peritonitis.

#### Surgical technique

The DCS was performed by resecting the affected small intestine segment. Subsequently, we inserted a fragment of a chest tube (24 to 28 fr), joining both intestinal strands, and sutured it with two silk ligatures. We then supplied a posterior laparostomy with negative pressure therapy (NPT). To perform negative pressure therapy, we used the VIVANO® System (PAUL HARTMANN AG).

This kit contained:

- 1) an organ protection layer to cover abdominal content;
- 2) two pieces of pre-shaped foam and
- 3) the suction connection device.<sup>11</sup>

We provided a standard continuous pressure aspiration therapy between -80 and -120 mmHg. Subsequently, the aspiration system was replaced every 24 – 48 hours. When the patient improved an intestinal anastomosis was performed. This allowed us to conduct the surgery when local peritoneal or systemic conditions were more favorable (Fig. 1). If during the surgical review peritonitis persisted, another round of NPT was performed with the VIVANO® Tec Pro system for an additional 24 - 48 hours (according to the surgeon's critical evaluation).

#### CASE SERIES

Case 1: A 39-year-old male was admitted to the hematology department for the treatment of acute myeloid leukemia in stadium M3. He presented with total medullary aplasia, abdominal pain, fever, and generalized peritonism. An urgent abdominal computed tomography scan (CTS) showed perforated sigmoid diverticulitis. Urgent surgical laparotomy revealed generalized peritonitis, sigmoid perforation and secondary affection of jejunal loop. The patient remained hemodynamically stable during surgery with metabolic acidosis (pH = 7.16). Therefore, 10 cm jejunal resection with TIS placement, sigmoid colon resection and NPT with VIVANO® were performed. After 48 hours no evidence of peritonitis was observed and manual jejuno-jejunal anastomosis with a terminal colostomy (Hartmann) and definitive closure of the abdominal wall was performed. After slow recuperation secondary to the patient's concomitant myeloid leukemia the

Figure 1. A. "Intestinal shunt" with thoracostomy tube nº 28. B. Final intestinal anastomosis

patient could be discharged after 2 months of hospitalization and successful introduction of early oral feeding.

Case 2: A 65-year-old woman treated with corticosteroids for rheumatoid arthritis suffered a road traffic accident. She presented in the emergency room 48 hours later with vomiting and abdominal pain. CTS demonstrated pneumoperitoneum requireing an urgent laparotomy. In the operating room, we saw a 2 cm jejunal perforation and repaired it surgically. On the fifth postoperative day, the patient developed fever (> 38°C) and hypotension requireing vasopressors. Another laparotomy was performed showing evidence of diffuse peritonitis and intestinal leakage between suture points. We performed the resection of the jejunal segment followed by TIS with NPT. The cavity was revised after 48 hours with signs of active peritonitis and vacuum therapy was prolonged. After another 48 hours, a significant clinical improvement without peritonitis was observed what allowed us to perform a jejuno-ileal anastomosis. Initially, we observed a satisfactory evolution with the tolerance of the oral route nutrition but 8 days later clinical course was complicated by acute cholecystitis. Despite performing an urgent cholecystectomy, patient's general condition remained severe. 6 days after the last surgical intervention the patient died

Case 3: A 73-year-old male was admitted to the General

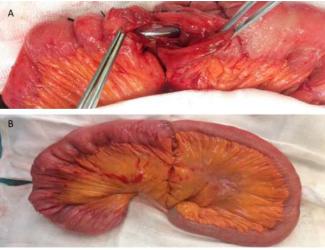

Surgery Ward with a partial small bowel obstruction. Three days after admission his clinical status deteriorated. Increasing abdominal pain and peritonism urged us to perform a laparotomy. We saw jejunal perforation secondary to a jejunal flange that was responsible for the torsion and ischemia of the affected loop and generalized peritonitis. During the intervention, the patient had significant hypotension and metabolic acidosis (pH = 7.28), so that we decided to perform an intestinal resection and TIS with NPT. After 48 hours abdominal revision revealed persistent peritonitis so that the anastomosis and closure of the abdominal appendage were deferred for another 48 hours. This time the patient remained in the ICU with NPT. Successful evolution afterwards allowed us to discharge the patient in 10th postoperative day.

#### DISCUSSION

Late-diagnosed perforations or anastomotic leakages in the small intestine are often catastrophic. Their incidence is higher in immunocompromised (due to corticosteroids or malignancy), malnourished, septic patients. Such leasions present with diffuse peritonitis and septic shock, dramatically increasing morbidity and mortality (60 - 100%).<sup>12</sup> For this reason, the classical approach would be to avoid anastomosis and perform derivative enterostomata. More recently, in cases of septic shock secondary to intestinal perforation, the clinical guidelines of the World Society of Emergency Surgery<sup>13–16</sup> propose to apply the concept proposed by Stawicki *et al.*<sup>17</sup> of DCS and NPT.

DCS was initially designed for trauma patients. However, definitive surgery in a patient with severe alteration of their physiology may present adverse results, regardless of the origin of the damage. For this reason, rapid surgical management for the hemorrhage or contamination, without further major tissue injury, followed by early transfer to the intensive care unit (ICU) for resuscitation and physiological correction (acidosis, coagulopathy, and hypothermia) before performing the definitive surgery is now accepted for sepsis secondary to peritonitis.<sup>18</sup> This staged management allows subsequent reconstruction of the lesions in a more favorable physiological condition.

The literature suggests DCS with affected bowel resection leaving both ends closed with mechanical sutures. There are two problems with this approach. Firstly it requires discontinuation of the intestinal transit. Secondly, it increases the possibility of intestinal leakage, which can worsen the peritonitis. In this context, our team has modified the technique using the TIS, which allows the physiological intestinal transit and decreases the pressures in the proximal cap that is often responsible for the leakage of intestinal contents through the staples and increasing the edema of the proximal end, putting the safety of the deferred anastomosis at risk.

It is evident that the appropriate selection of patients is necessary to perform this staged surgery.<sup>6</sup> The overuse of this procedure in patients who do not need it may increase the number of unnecessary surgeries, prolong the stay in the ICU and increase the risk of developing an enterocutaneous fistula. However, there is no sufficient data to establish the criteria to select patients that might have an indication to perform damage control with TIS surgery. However, in patients with generalized peritonitis and septic shock requiring vasopressors, patients with coagulopathy or acidosis, or those patients with risk factors (e.g. immunocompromised), an anastomosis would probably fail owing to the severe physiological compromise. So, in this extreme situation, it seems logical that deferring the anastomosis may result in a better outcome.

The use of a laparostomy with NPT improves the perioperative mortality rate even in non-trauma patients with abdominal symptoms. It reduces the risk of compartment syndrome, increases abdominal perfusion, decreasing the risk of renal, cardiac or pulmonary failure.<sup>19</sup> However, it is important not to prolong the final closure of the wall, longer duration of open abdomen management and the greater number of serial abdominal explorations increase the risk of complications. Khan *et al.*<sup>18</sup> determined that closure before the seventh day decreases postoperative morbidity, although it increases the risk of respiratory failure. Therefore, our team proposes the TIS with NPT to optimize the patient's general condition while trying not to prolong the open abdomen over 96 hours.

#### CONCLUSION

In conclusion, although the evidence we present is scarce, we believe TIS is an additional tool in damage control surgery. In the cases presented above, this technique allowed performing a delayed anastomosis, without the necessity of an enterostomy formation. Further studies will be necessary to confirm the effectiveness of this technical proposal, as well as to establish its clinical indications.

#### References

- [1] J. Cohen, J.-L. Vincent, N. K. Adhikari, F. R. Machado, D. C. Angus, T. Calandra, K. Jaton, S. Giulieri, J. Delaloye, S. Opal *et al.*, "Sepsis: a roadmap for future research," *The Lancet infectious diseases*, vol. 15, no. 5, pp. 581–614, 2015.
- [2] C. Fleischmann, A. Scherag, N. K. Adhikari, C. S. Hartog, T. Tsaganos, P. Schlattmann, D. C. Angus, and K. Reinhart, "Assessment of global incidence and mortality of hospital-treated sepsis. current estimates and limitations," *American journal of respiratory and critical care medicine*, vol. 193, no. 3, pp. 259–272, 2016.
- [3] D. C. Angus and T. Van der Poll, "Severe sepsis and septic shock," N Engl J Med, vol. 369, pp. 840–851, 2013.
- [4] Z. Ye-Ting and T. Dao-Ming, "Systemic inflammatory response syndrome (sirs) and the pattern and risk of sepsis following gastrointestinal perforation," *Medical science monitor: international medical journal* of experimental and clinical research, vol. 24, p. 3888, 2018.
- [5] A. Leppäniemi, E. J. Kimball, M. Malbrain, Z. J. Balogh, J. De Waele et al., "Management of abdominal sepsis: a paradigm shift?" Anaesthesiology intensive therapy, vol. 47, no. 4, pp. 400–408, 2015.
- [6] D. Weber, C. Bendinelli, and Z. Balogh, "Damage control surgery for abdominal emergencies," *British Journal of Surgery*, vol. 101, no. 1, pp. e109–e118, 2014.
- [7] B. C. Morse, J. P. Simpson, Y. R. Jones, B. L. Johnson, B. M. Knott, and J. A. Kotrady, "Determination of independent predictive factors for anastomotic leak: analysis of 682 intestinal anastomoses," *The American Journal of Surgery*, vol. 206, no. 6, pp. 950–956, 2013.
- [8] M. Schein, P. N. Rogers, A. Leppäniemi, and D. Rosin, Schein's Common Sense Prevention and Management of Surgical Complications: For surgeons, residents, lawyers, and even those who never have any complications. Tfm Publishing Limited, 2013.
- [9] S. S. Survivability, "Naval war publication 3–20.31," Washington, DC: Department of Defense, 1996.

- [10] J. Rezende-Neto, T. Rice, E. S. Abreu, O. Rotstein, and S. Rizoli, "Anatomical, physiological, and logistical indications for the open abdomen: a proposal for a new classification system," *World Journal* of Emergency Surgery, vol. 11, no. 1, p. 28, 2016.
- [11] "Vivano es un innovador sistema médico para el tratamiento de heridas mediante presión negativa." Feb 2019. [Online]. Available: https://www.hartmann.info/es-es/brands/vivanoystem.
- [12] S. Sharma, S. Singh, N. Makkar, A. Kumar, and M. S. Sandhu, "Assessment of severity of peritonitis using mannheim peritonitis index," *Nigerian Journal of Surgery*, vol. 22, no. 2, pp. 118–122, 2016.
- [13] C. A. Ordóñez, Á. I. Sánchez, J. A. Pineda, M. Badiel, R. Mesa, U. Cardona, R. Arias, F. Rosso, M. Granados, M. I. Gutiérrez-Martínez et al., "Deferred primary anastomosis versus diversion in patients with severe secondary peritonitis managed with staged laparotomies," *World journal of surgery*, vol. 34, no. 1, pp. 169–176, 2010.
- [14] R. Kafka-Ritsch, F. Birkfellner, A. Perathoner, H. Raab, H. Nehoda, J. Pratschke, and M. Zitt, "Damage control surgery with abdominal vacuum and delayed bowel reconstruction in patients with perforated diverticulitis hinchey iii/iv," *Journal of Gastrointestinal Surgery*, vol. 16, no. 10, pp. 1915–1922, 2012.

- [15] A. W. Kirkpatrick, D. J. Roberts, P. D. Faris, C. G. Ball, P. Kubes, C. Tiruta, Z. Xiao, J. K. Holodinsky, P. B. McBeth, C. J. Doig *et al.*, "Active negative pressure peritoneal therapy after abbreviated laparotomy: the intraperitoneal vacuum randomized controlled trial," *Annals of surgery*, vol. 262, no. 1, p. 38, 2015.
- [16] M. Sartelli, F. Catena, F. M. Abu-Zidan, L. Ansaloni, W. L. Biffl, M. A. Boermeester, M. Ceresoli, O. Chiara, F. Coccolini, J. J. De Waele et al., "Management of intra-abdominal infections: recommendations by the wses 2016 consensus conference," *World Journal of Emergency Surgery*, vol. 12, no. 1, p. 22, 2017.
- [17] S. P. Stawicki, A. Brooks, T. Bilski, D. Scaff, R. Gupta, C. W. Schwab, and V. H. Gracias, "The concept of damage control: extending the paradigm to emergency general surgery," *Injury*, vol. 39, no. 1, pp. 93–101, 2008.
- [18] A. Khan, L. Hsee, S. Mathur, and I. Civil, "Damage-control laparotomy in nontrauma patients: review of indications and outcomes," *Journal* of Trauma and Acute Care Surgery, vol. 75, no. 3, pp. 365–368, 2013.
- [19] N. Goussous, B. D. Kim, D. H. Jenkins, and M. D. Zielinski, "Factors affecting primary fascial closure of the open abdomen in the nontrauma patient," *Surgery*, vol. 152, no. 4, pp. 777–784, 2012.

## Novel, self-made and cost-effective technique for closed-incision negative pressure wound therapy

Dominik A. Walczak, Maciej Grajek, Marcin Zeman, Tomasz Pałka, Mathias Kalkum, Mirosław Dobrut, Piotr Drozdowski, Rafał Ulczok, Karolina Donocik, Adam Maciejewski, Łukasz Krakowczyk

#### **TOOLS AND TECHNIQUES**

Abstract—Background: It has been suggested that applying the negative pressure wound therapy (NPWT) to a closed surgical incision may hasten the healing of the incision and decrease the incidence of wound healing complications. The goal of this study is to present the new idea of a simple, self-made, low-cost wound vacuum dressing for closed-incision NPWT that may become an alternative to currently manufactured medical industry products.

Method: We designed a simple dressing for closed-incision NPWT from gauze pads, polyurethane adhesive film, stoma paste, and a drain tube. Negative pressure was created using a standard 50 ml syringe connected to the drain. First, the dressing was applied to the wound model and on the healthy volunteer. Finally, the dressing was applied to 10 patients after low anterior rectal resection. The vacuum dressing was left in place for 3 days, then changed and placed once more for the next 3 days.

Results: We did not observe any adverse effects associated with the dressing. All postoperative wounds healed properly. 18 out of 20 dressings were still air-tight 72h post-placement.

Conclusions: This simple, self-made dressing for NPWT is safe and effective and may decrease the wound infection rate. However future studies are needed to confirm that hypothesis.

*Keywords*—NPWT; vacuum-assisted closure; surgical site infection; closed incision negative-pressure wound therapy

#### INTRODUCTION

**N** EGATIVE Pressure Wound Therapy (NPWT) is an accepted way of treating chronic wounds or supporting skin grafts. However, there is an emerging body of literature describing a novel application of NPWT to surgical incisions healing by primary intention. It has been suggested that applying NPWT to a closed surgical incision may hasten the healing of the incision and decrease the incidence of complications, such as infection or wound dehiscence.<sup>1</sup> However, these systems are quite expensive, making their usage limited in developing countries.

This paper presents a novel method of simple, self-made, low-cost wound vacuum dressing that may become an alternative to commercially available medical products.

Manuscript received 29.11.2019; revised 05.03.2020. This work did not receive any financial support.

Author affiliations: Department of Oncological and Reconstructive Surgery, Maria Sklodowska-Curie Institute-Oncology Center, Gliwice, Poland, (DW, MG, MZ, TP, MD, PD, RU, KD, AM, ŁK); Department of General and Visceral Surgery, Tirschenreuth County Hospital, Tirschenreuth, Germany, (MK)

\*Correspondence to: Dominik Walczak: dr.dominikwalczak@gmail.com

Equipment necessary for dressing application:

- 1) 10 x 10 cm gauze pads
- 2) dressing impregnated with paraffin wax (e.g., Grasolind, Jelonet)
- 3) drape (polyurethane adhesive film e.g., Hydrofilm, PAUL HARTMANN AG, Germany)
- 4) 50 ml syringe with a luer lock
- 5) stoma paste
- 6) drain intravenous extension set with a clamp and a luer access split-septum
- 7) peripheral venous catheter (PVC) film dressing

#### DRESSING APPLICATION TECHNIQUE

The dressing should be applied at the end of the surgical procedure.

- 1) Dry the peri-wound skin.
- Cut 5 cm wide strips of ointment dressing (e.g., Grasolind, etc.) and place it over the wound (half the size of the gauze pad)
- 3) Fold the gauze pads once and cover the wound, then similarly create the second layer.
- 4) Measure and trim the drape to cover the gauze with an additional border of 2 3 cm
- 5) Apply the drape over the gauze, including about 2 3 cm of the surrounding skin (Fig. 1).
- 6) Create a small aperture (0.5 1 cm in diameter) in the drape at the upper pole of the dressing. Create a space between two layers of folded gauze pads.
- 7) Insert the drain into created space.
- 8) Cover the aperture in the drape (where the drain enters the dressing) with the stoma paste.
- 9) Adhere 2 PVC film dressings over the aperture and around the drain to provide airtightness (Fig. 2).
- 10) Evacuate residual air with a syringe to create negative pressure.

The vacuum dressing was left in place for 72 hours. The wound exudate was collected in the gauze (Fig. 3). Initially, the dressing was applied to the wound model and on the healthy volunteer to measure the negative pressure by a liquid column depending on the size of the wound and the amount of air which was removed with a syringe (Fig. 4) (Tab. I). A self-made liquid column manometer filled with distilled water was used to measure the pressure. Experimental assays were

Medigent.org @ DOI: 10.18487/npwtj.v7i1.56

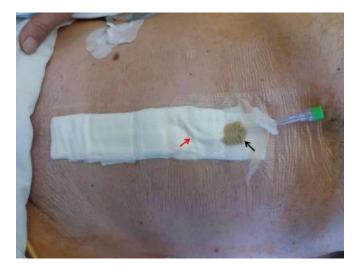

Figure 1. Dressing applied to the wound after low anterior rectal resection. Black arrow — stoma paste covering the aperture were drain (i.e., intravenous extension set) enters the dressing; red arrow — drain between the two layers of a gauze pad.

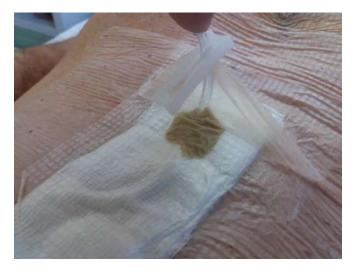

Figure 2. Two PVC film dressings adhered together over the orifice and around the drain to provide airtightness.

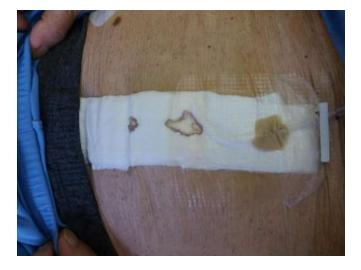

Figure 3. The vacuum dressing after 72 hours.

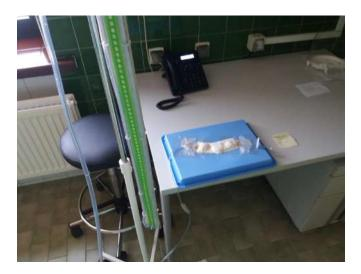

Figure 4. Dressing applied to the wound model with a liquid column to measure negative pressure.

Table I The table shows the approximate amount of air that should be removed with a syringe to achieve a certain negative pressure (mean values of five trial runs for each dressing length on a healthy volunteer ).

Negative pressure Dressing length	40 mmHg	70 mmHg	100 mmHg
15 cm	40 ml	50 ml	60 ml
25 cm	45 ml	62 ml	75 ml

performed at room temperature (~21 - 24 °C). The values in centimeters of  $H_2O$  were transformed to millimeters of mercury (mmHg) with the on-line calculator.<sup>2</sup>

Subsequently, the dressing was applied to 10 patients after a lower anterior rectal resection. This pilot study was approved by the Bioethics Committee at the Oncology Center, Gliwice, Poland. All patients have given their written informed consent to participate in the study and receive this type of dressing. The negative pressure of approximately -80 to -100 mmHg was created with a standard 50 ml syringe connected to the drain. The vacuum dressing was left in place for 3 days, then changed and placed one more time for the next 3 days. We did not observe any adverse effects due to the dressing application. All postoperative wounds healed properly. 18 out of 20 dressings were airtight after 72 hours post-application. The individual in Fig. 1 has given his written informed consent to publish the photographs.

#### DISCUSSION

A similar self-made and cost-effective technique for closed-incision NPWT was initially described by Oliver Muensterer and Richard Keijzer, who used vacuum dressing after a single incision pediatric laparoscopic appendectomy.<sup>3</sup> Gauze (5x5 cm) used in their study was folded two times and covered with a biooclusive dressing. The air was evacuated with 22-G needle on a 10 ml syringe which was passed subcutaneously from outside the dressing into the gauze. The authors applied a dressing and measured the negative

pressure by a liquid column. Over five runs, the negative pressure ranged from -34 mmHg to -44 mmHg. We previously described the use of this technique in larger wounds (i.e. after open appendectomy or ileostomy reversal). However, the size of the wound was still a limit.<sup>4</sup> Hypothetically, larger wounds could be covered with the technique proposed by Muensterer and Keijzer, but more than one subcutaneous injection should be performed to evacuate excess air and generate adequate negative pressure. It should be emphasized that every additional injection is connected with a higher risk of complications like hematoma formation. Moreover, this type of dressing could be applied only on an anesthetized patient.

The technique we present in the current paper may be used on a wound of every size and almost in any location. Application is painless so it could be reapplied after 3 days or when the dressing depressurizes. With this method, we are able to create negative pressure lower than -100 mmHg (similar to the level produced by commercially available, pump-activated vacuum dressings). Finally, the dressing is cost-effective as its total prize depends on the type and amount of materials used however it should not exceed 10\$. The cost of commercially available negative pressure wound therapy products is usually twenty times higher.

#### Conclusions

This simple, self-made dressing for closed-incision Negative Pressure Therapy is a safe and cost-effective alternative for commercially available NPWT systems. However future studies are necessary to confirm its noninferiority to other forms of NPWT.

#### References

- [1] A. Scalise, R. Calamita, C. Tartaglione, M. Pierangeli, E. Bolletta, M. Gioacchini, R. Gesuita, and G. Di Benedetto, "Improving wound healing and preventing surgical site complications of closed surgical incisions: a possible role of incisional negative pressure wound therapy. a systematic review of the literature," *International wound journal*, vol. 13, no. 6, pp. 1260–1281, 2016.
- [2] "Convert cmh2o to mmhg conversion of measurement units," https: //www.convertunits.com/from/cmH2O/to/mmHg, accessed: 2020-03-31.
- [3] O. J. Muensterer and R. Keijzer, "A simple vacuum dressing reduces the wound infection rate of single-incision pediatric endosurgical appendectomy," *JSLS: Journal of the Society of Laparoendoscopic Surgeons*, vol. 15, no. 2, p. 147, 2011.
- [4] D. A. Walczak, M. Wojtyniak, P. W. Trzeciak, D. Pawełczak, and Z. Pasieka, "A simple and low-cost technique for closed incision negative-pressure therapy," *Negative Pressure Wound Therapy Journal*, vol. 4, no. 1, pp. 12–13, 2017.



### IMPROVING MEDICAL CARE

by supporting the use on new technologies in medicine



clinical trials and observational studies



mobile and web applications



medical registries



Optima

innovative medical devices

ZZ (9720-2985



telemedical and patient-oriented outcomes using mobile technologies



PROJECTS

Application designed for conducting a clinical trial in the field of pre-and postoperative nutrition. Medignet Foundation created in cooperation with Nutricia mobile application processing data in this area. The application is available on all platforms.



powered by Medigent

Application designed for conducting and evaluating a clinical trial on a group of patients testing new medical solutions. The application has been improved with a system which monitors daily quality of patient's life and data analysis.



Medical application for risk assessment of postoperative complications. The solution gives doctors a tool that supports their clinical decisions. Application enables to quickly and accurately estimate the real risk of postoperative complications of the patient. An additional advantage of the application is the ability to automatically generate printable reports, which signicitantly improves the work of doctors.

Foundation currently supports work on two IoT medical devices that will soon support home and hospital patient care.

PARTNERS

ConvaTec Johmon Johmon Dolpharma





